UMMTO, faculté de médecine, laboratoire d'anatomie générale, Dr Yebdri- Chabane, 2017

Les Muscles Du Bassin

m. ilio-psoas

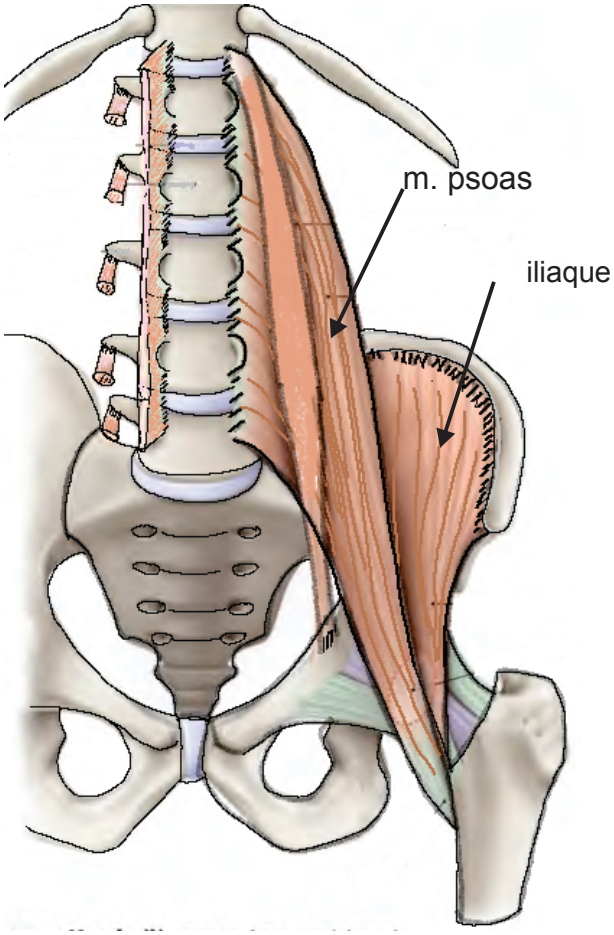

m. tenseur du fascia- lata (tenseur du tractus ilio-tibial)

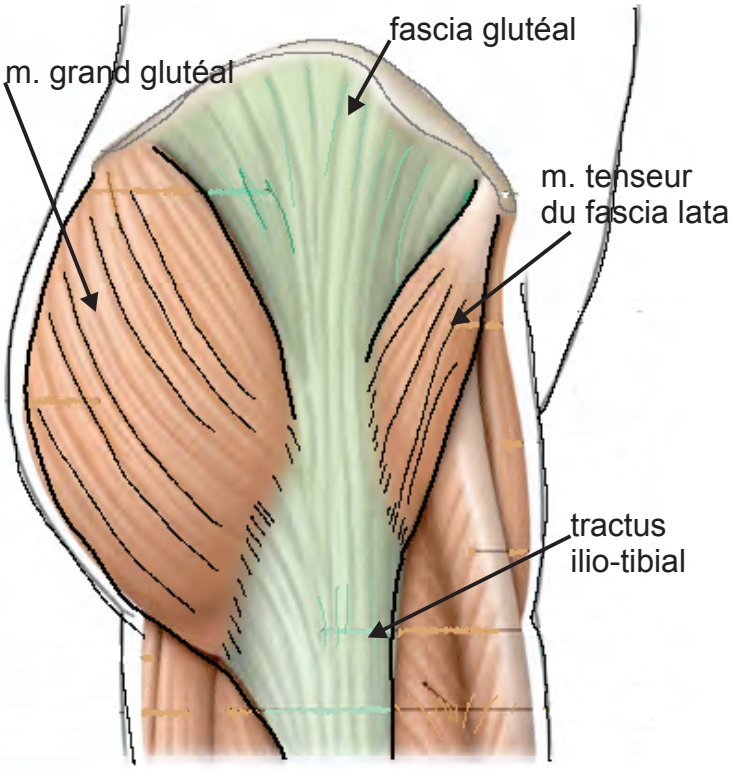

DR YEBDRI-CHABANE
2017

m. moyen glutéal (moyen fessier) vue latérale

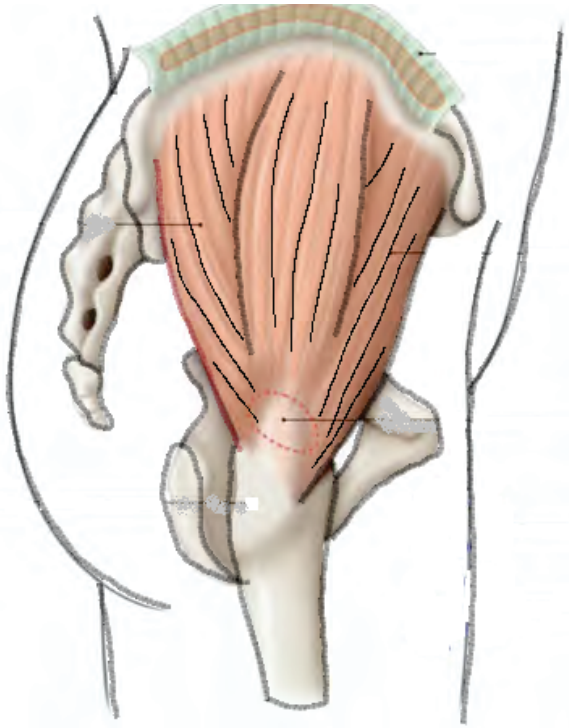

m. petit glutéal (petit fessier) vue latérale

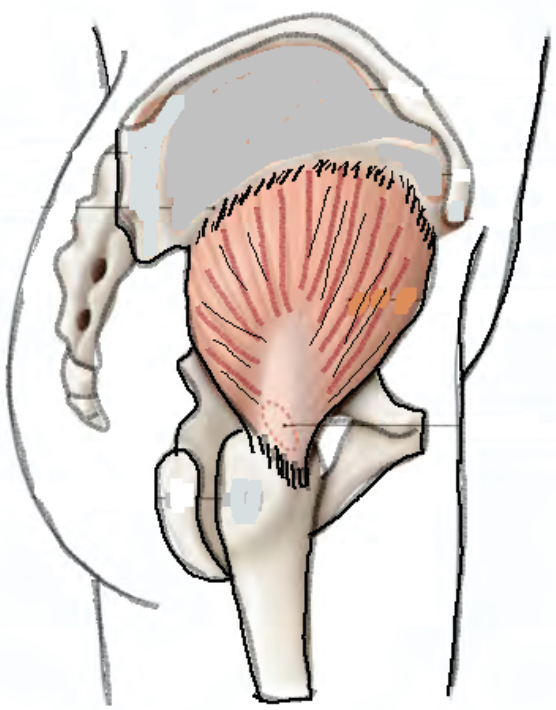

LES MUSCLES PELVI-TROCHANTERIENS

Vue postérieure

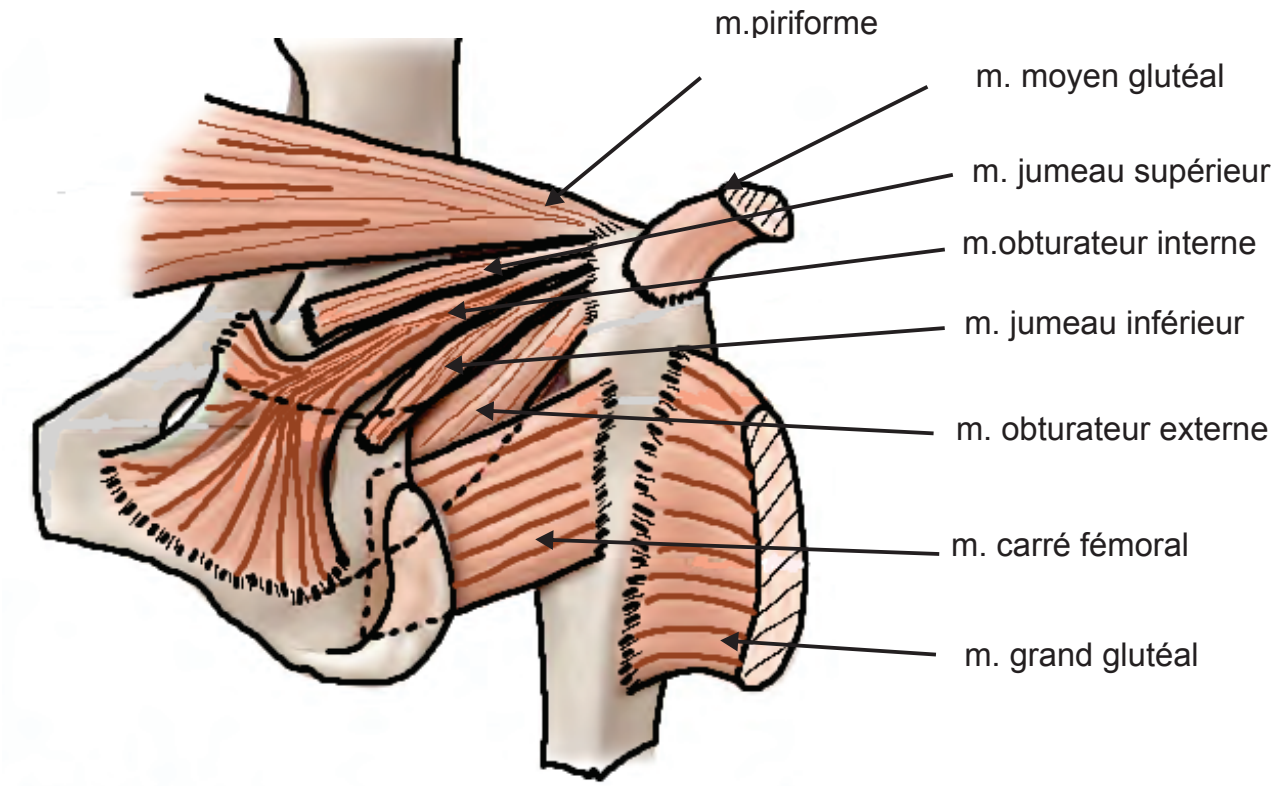

m. obturateur externe, vue antérieure

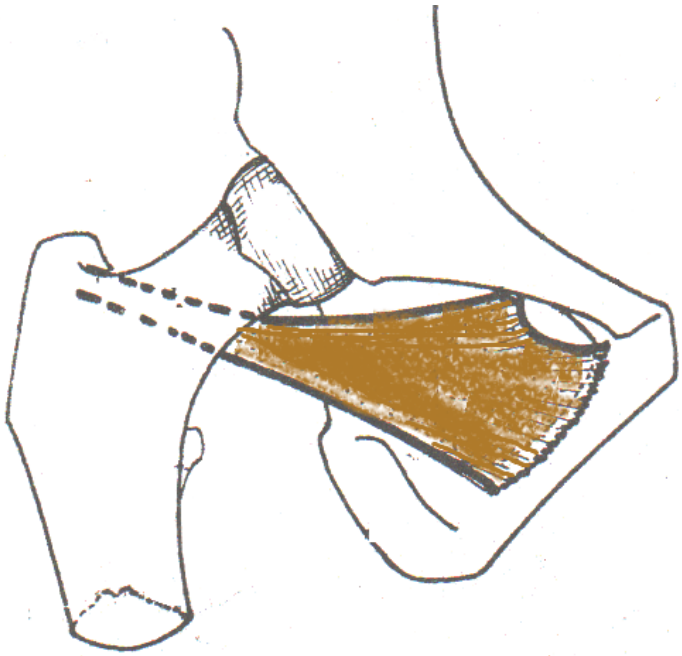

m. piriforme et obturateur interne vue endo-pelvienne

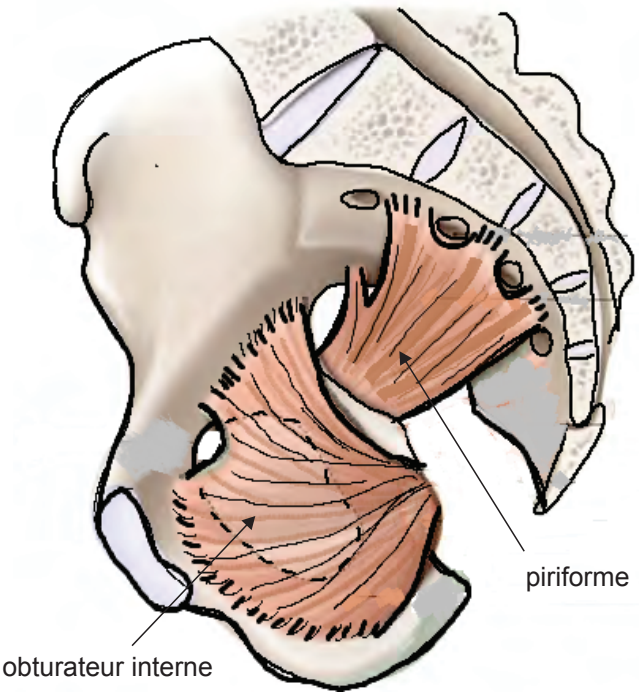

LES MUSCLES DE LA CUISSE

La loge antérieure

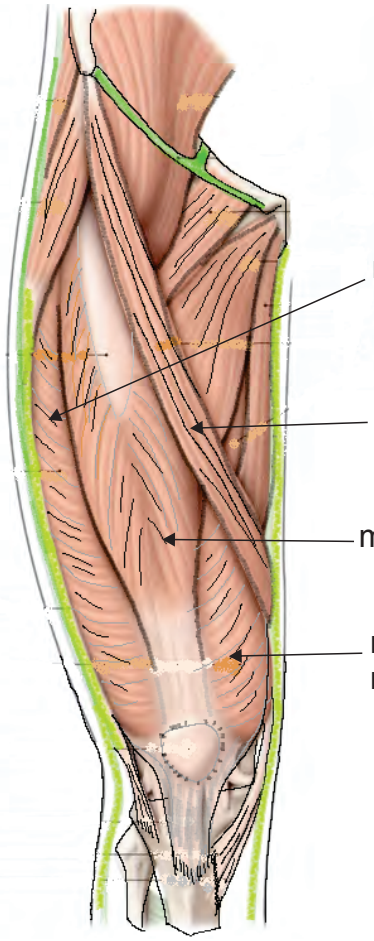

la loge médiale, vue antérieure

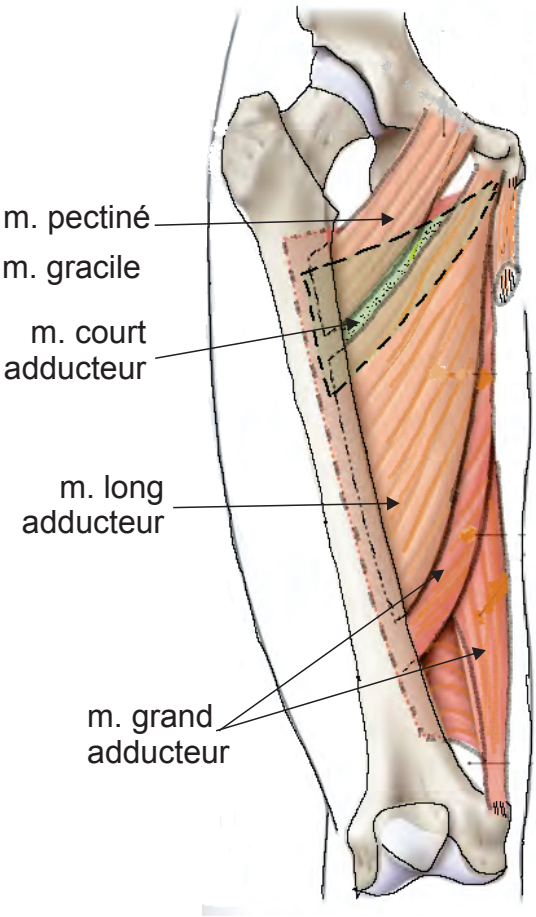

Dr YEBDRI-CHABANE
2017

La loge médiale, vue postérieure

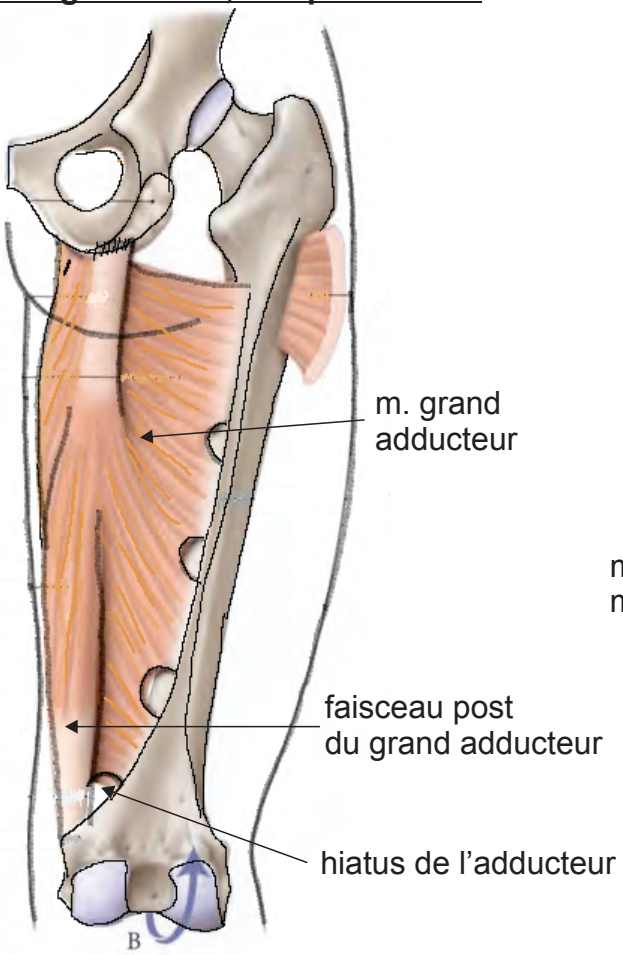

La loge postérieure : muscles ischio-jambiers

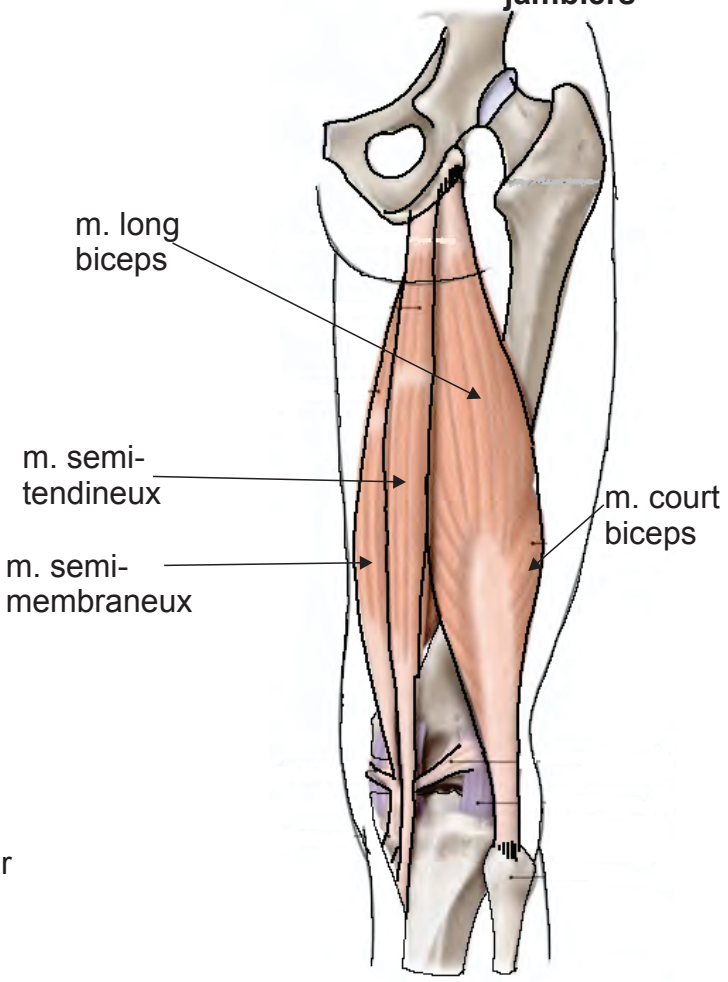

COUPE SAGITTALE DE LA CUISSE
passant par la loge médiale

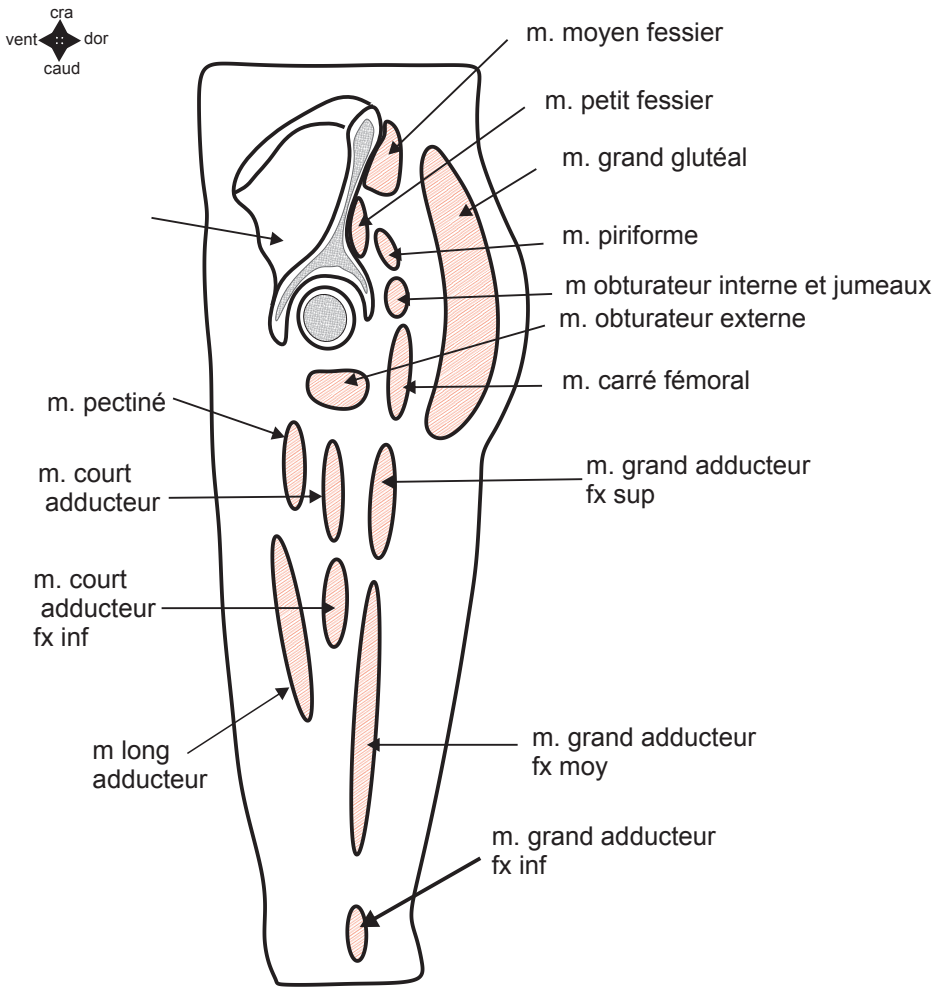

COUPE TRANSVERSALE DE LA CUISSE
passant par la partie moyenne
segment supérieur

Dr Yebdri-Chabane 2018

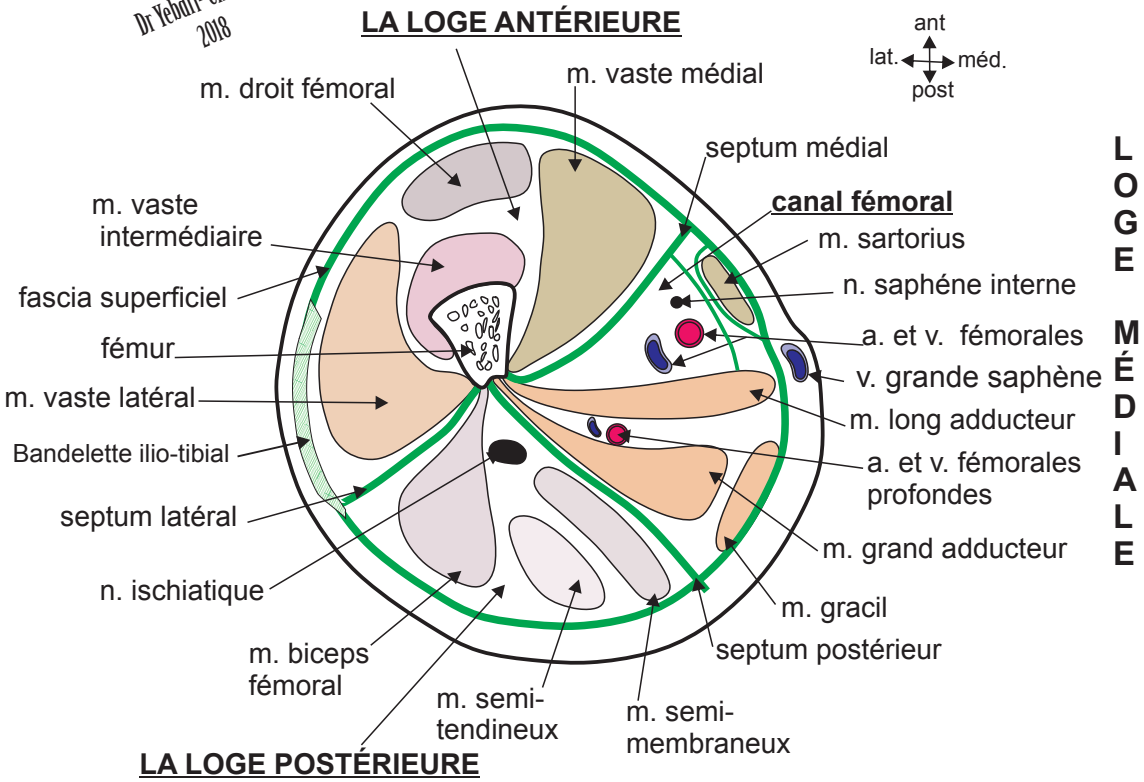

LES MUSCLES DE LA JAMBE
loge antérieure

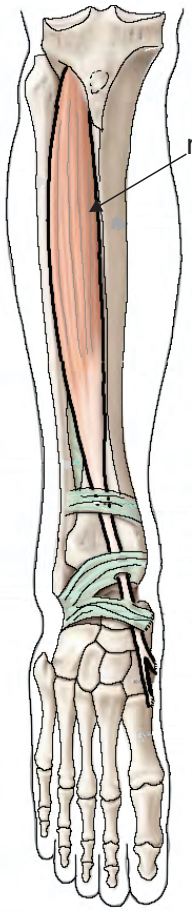

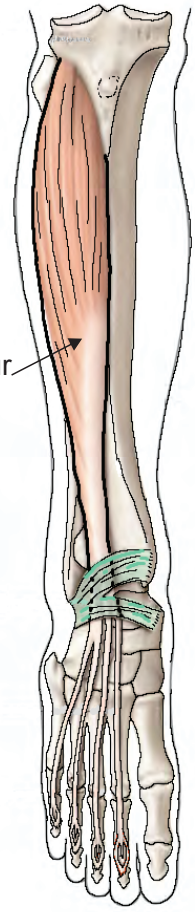

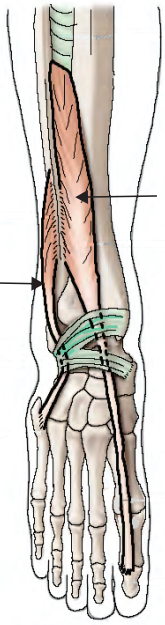

LES MUSCLES DE LA JAMBE
loge postérieure

le plan superficiel

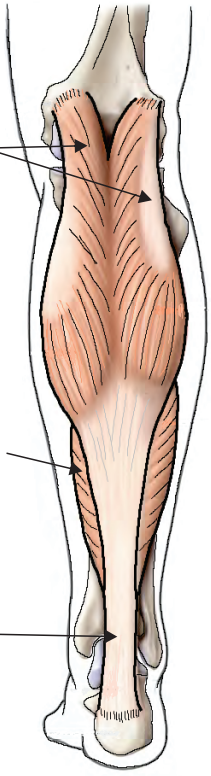

le plan profond

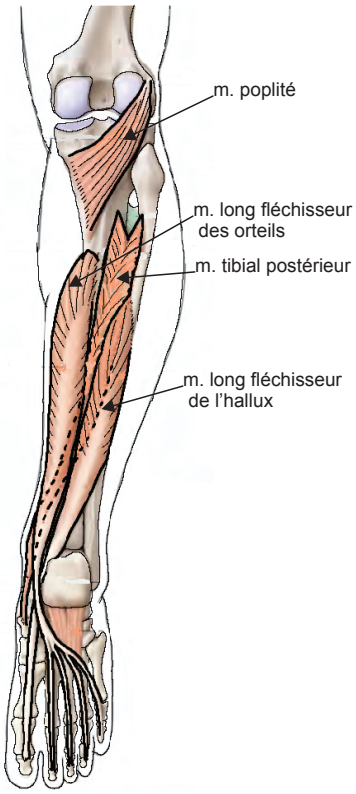

LA LOGE LATÉRALE

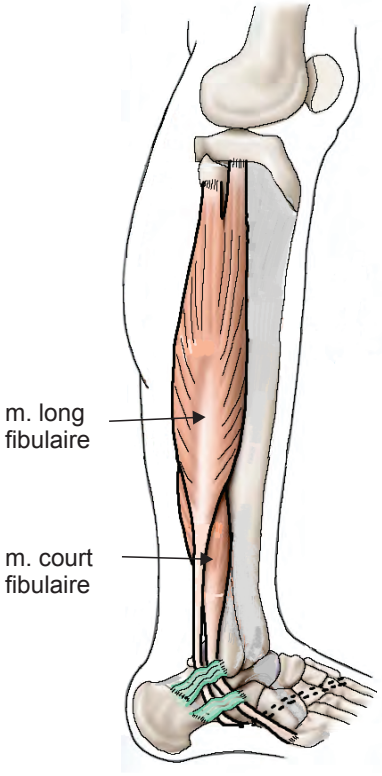

COUPE TRANSVERSALE DE LA JAMBE
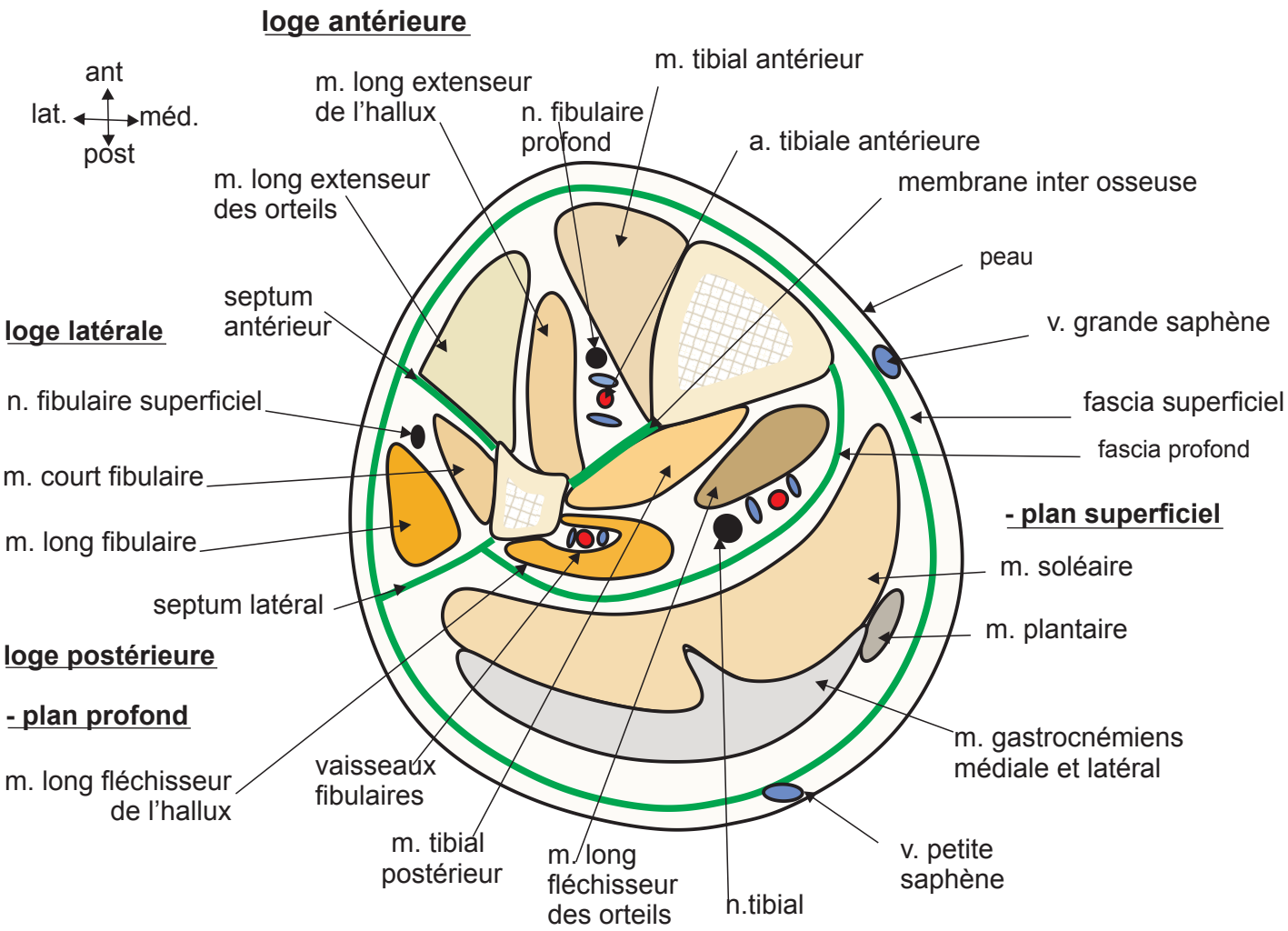
à l'union du 1/3 moyen et du 1/3 inférieur